# Chirurgické přístupy ke kostem

Tibia – mediální přístup



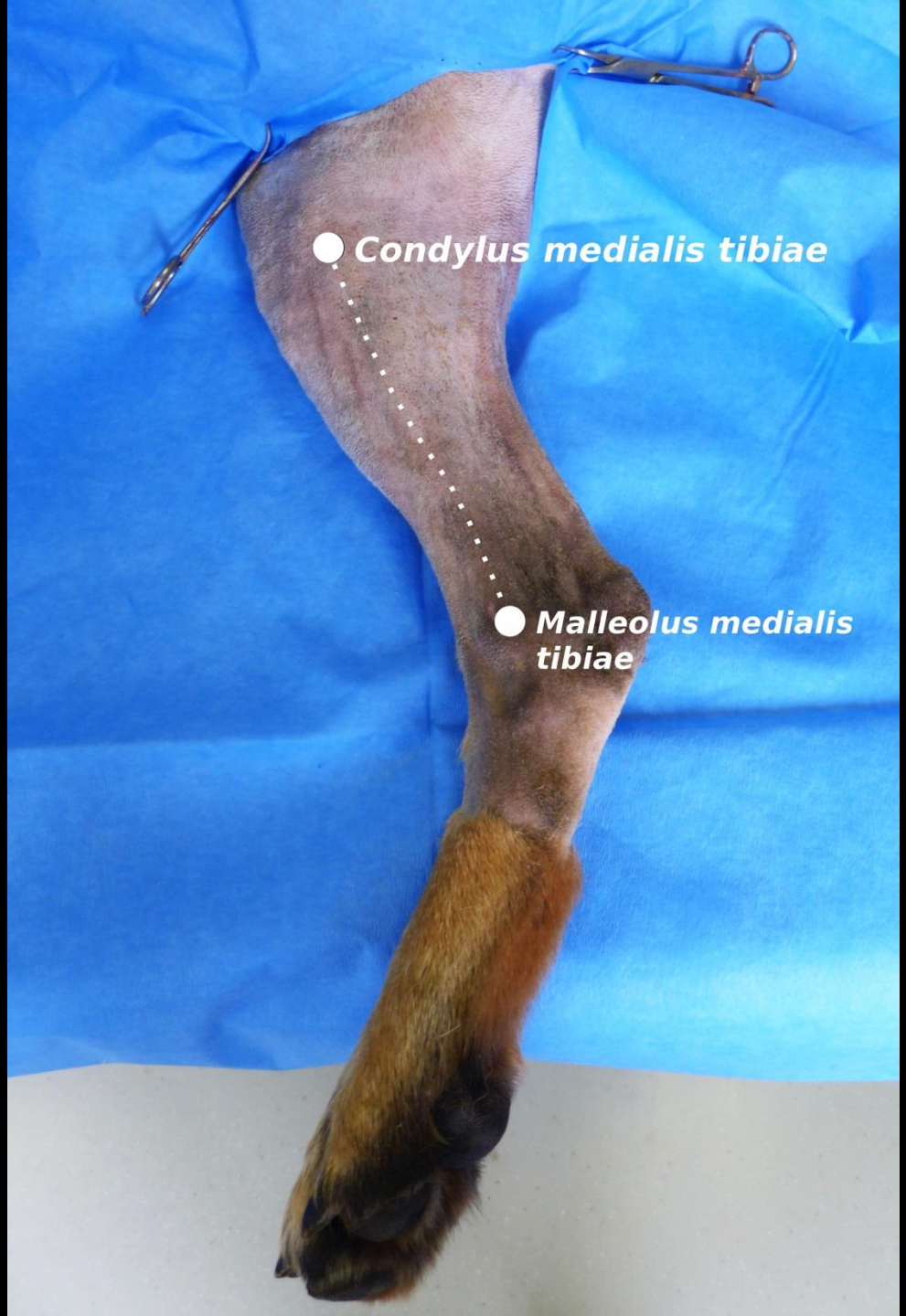

● *Condylus medialis tibiae*

● *Malleolus medialis tibiae*



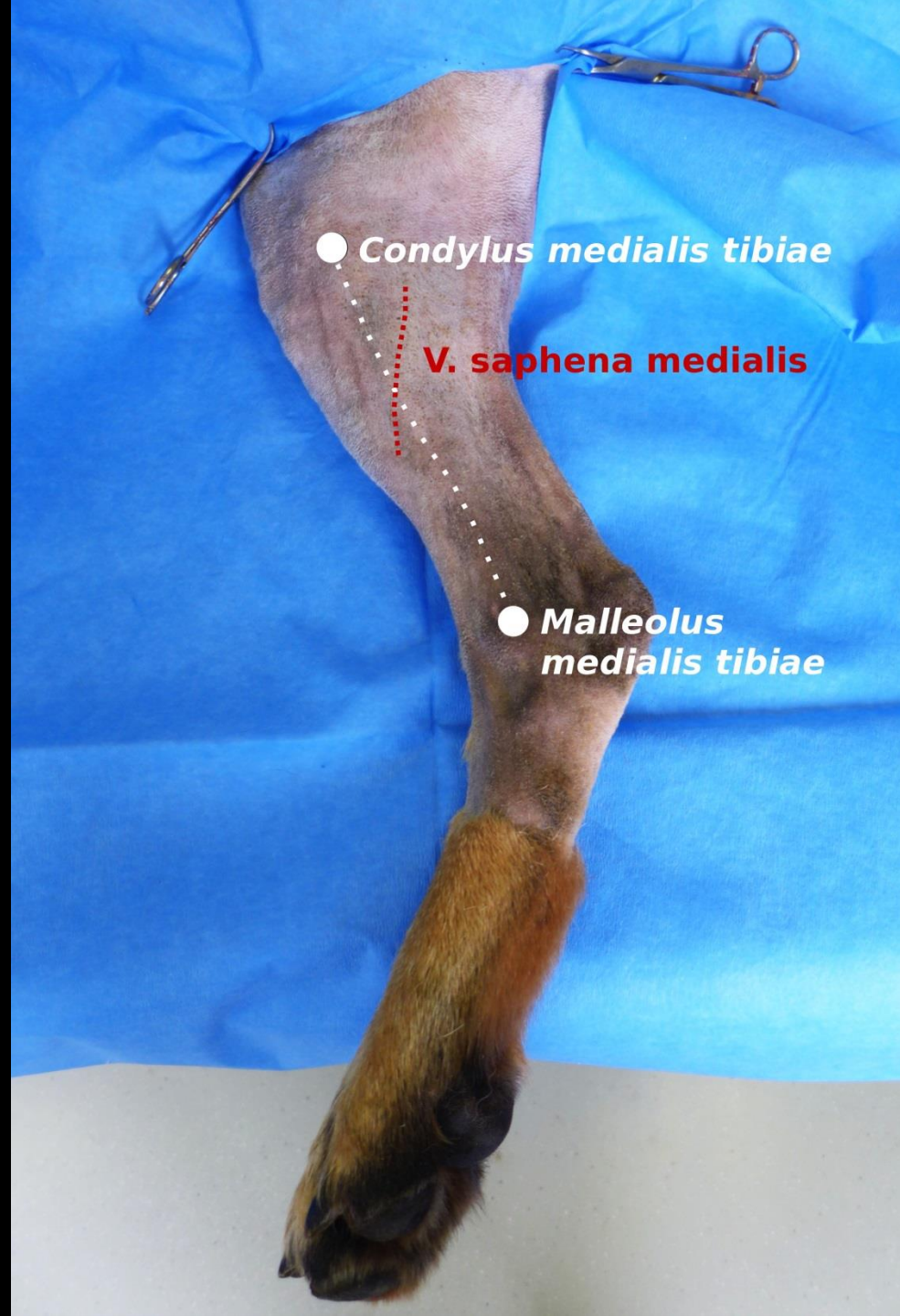

● *Condylus medialis tibiae*

**V. saphena medialis**

● *Malleolus medialis tibiae*





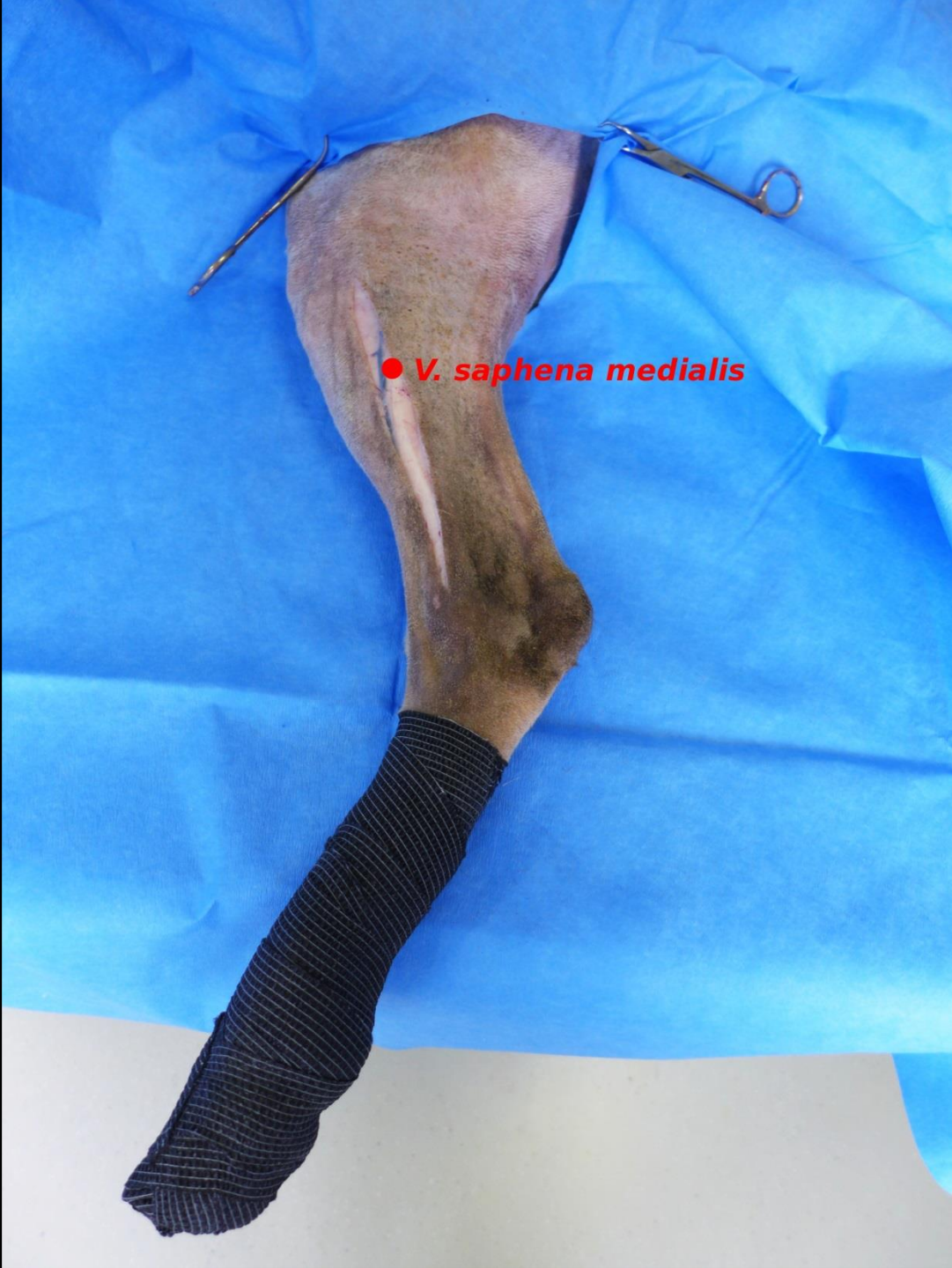

● *V. saphena medialis*

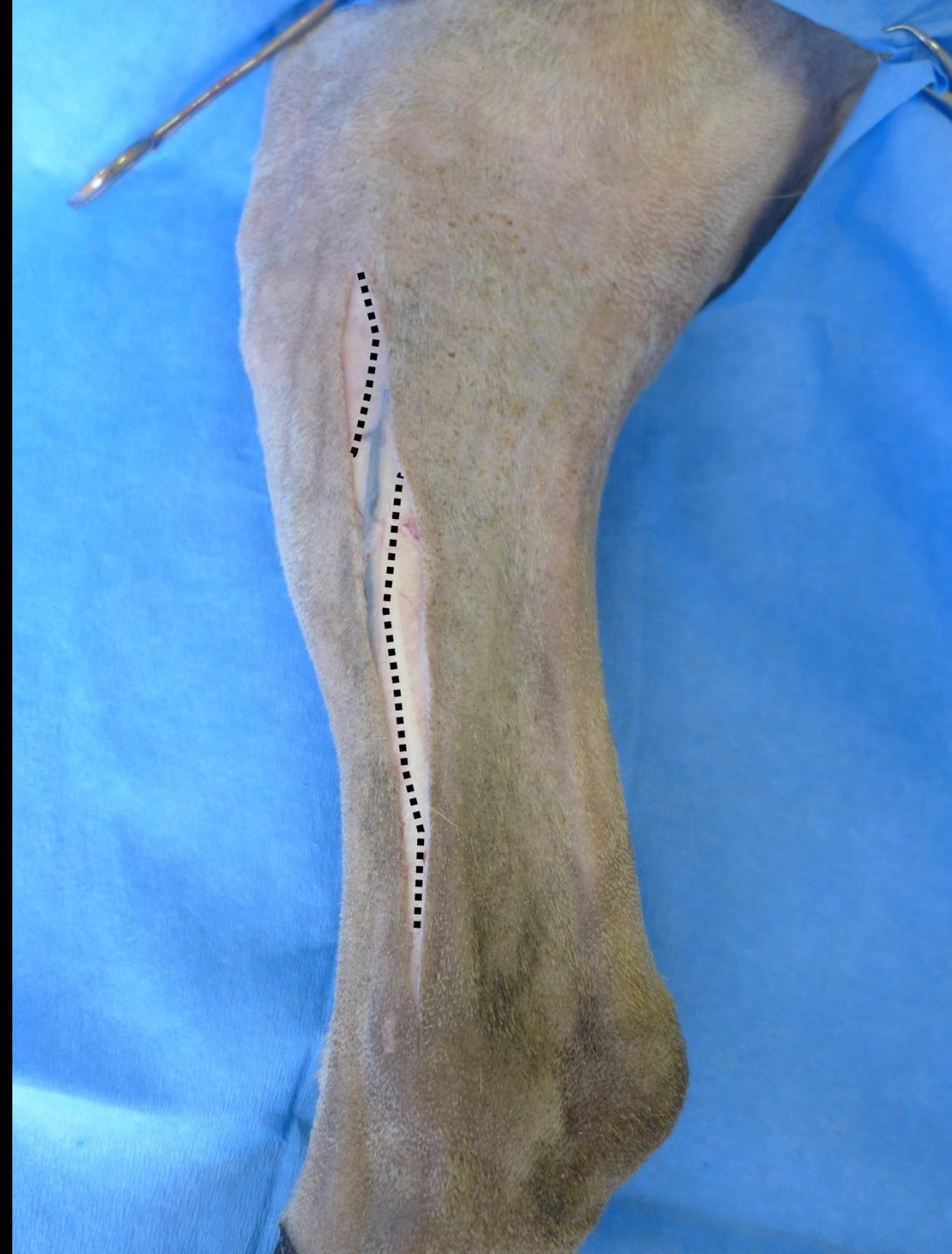

**N. saphenus** ✕  
**M. tibialis** ●  
**cranialis**

● **V. et a. saphena**  
**medialis**

**TIBIA** ●



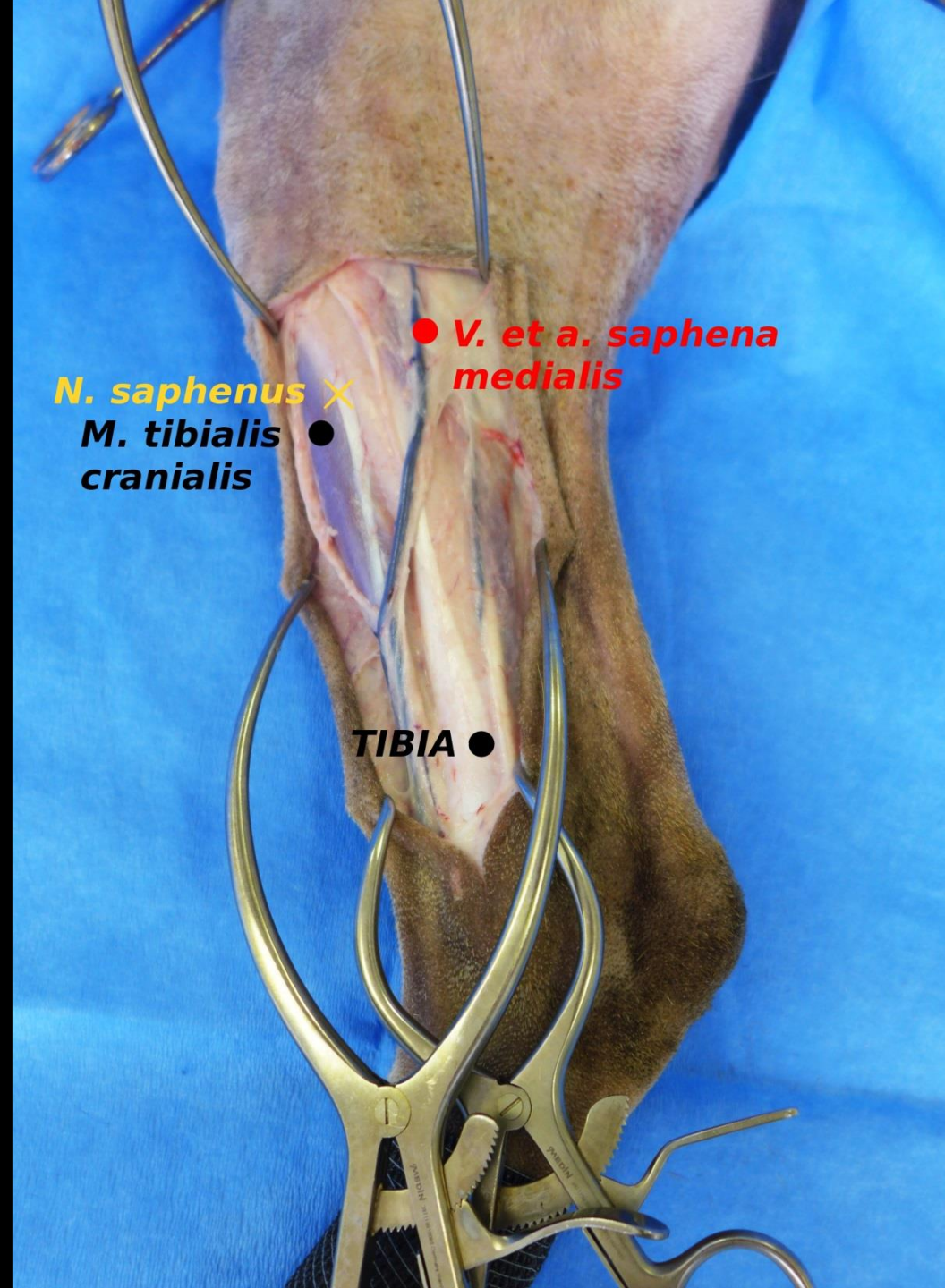

*N. saphenus* ✕  
*M. tibialis* ●  
*cranialis*

● *V. et a. saphena*  
*medialis*

*TIBIA* ●







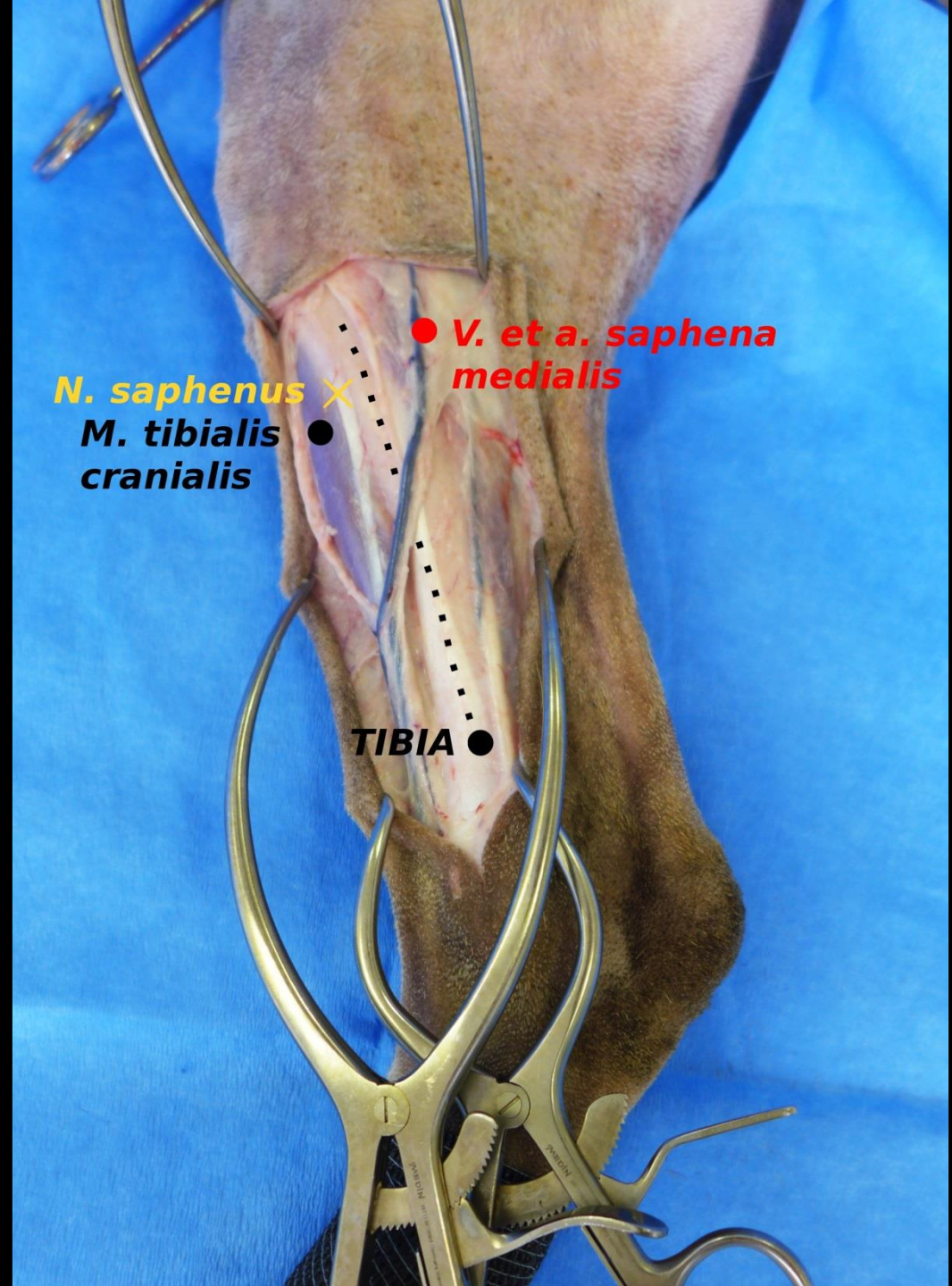

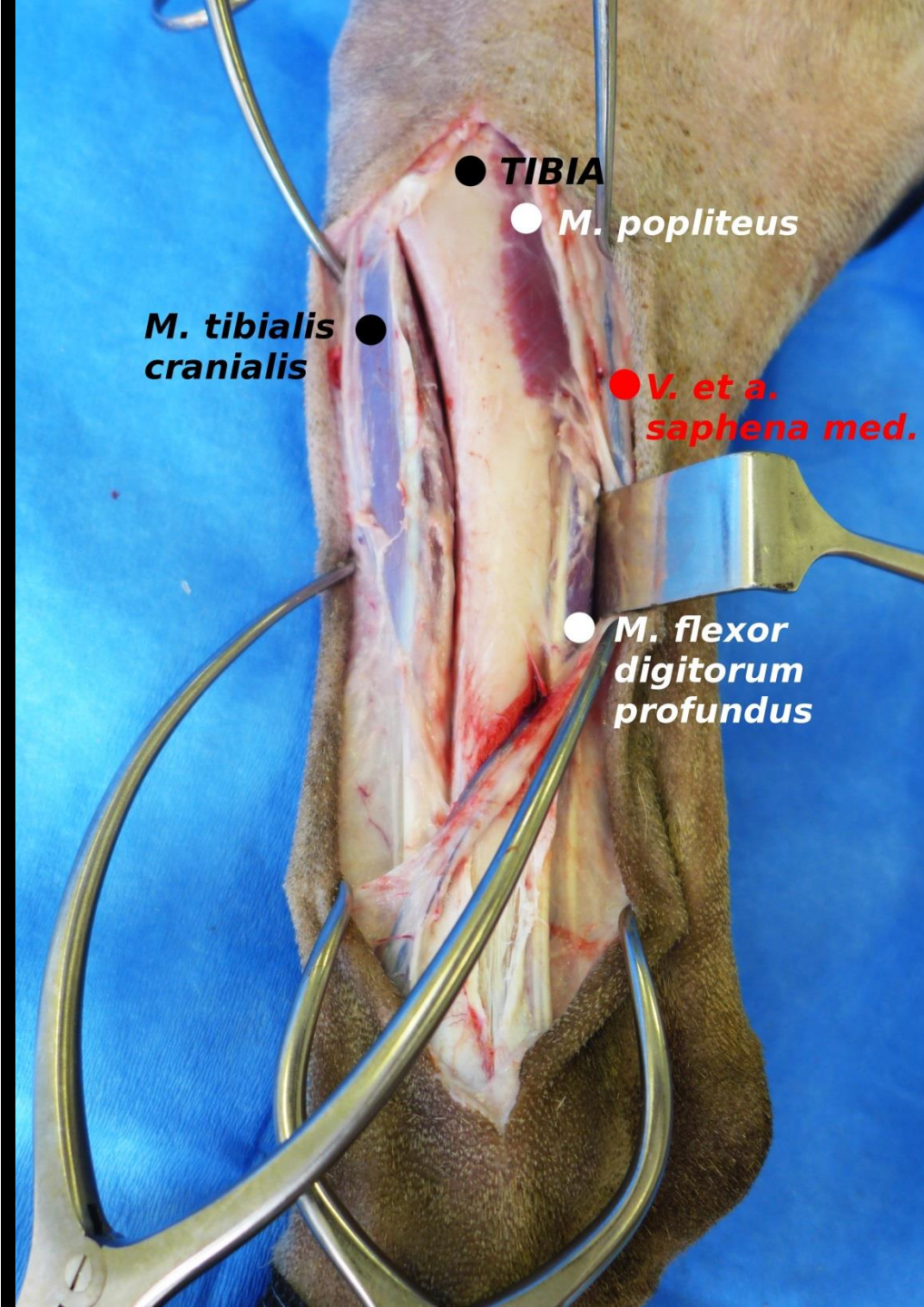

● **TIBIA**

● **M. popliteus**

● **M. tibialis  
cranialis**

● **V. et a.  
saphena med.**

● **M. flexor  
digitorum  
profundus**